Journal of Advances in Medical and Biomedical Research | ISSN:2676-6264

Combined HAGL and Bankart Lesions in an Adolescent Athlete with Ligamentous Laxity and Recurrent Shoulder Dislocation



Dept. of Orthopedics, Faculty of Medicine, Hamadan University of Medical Sciences, Hamadan, Iran

Article Info

doi 10.30699/jambs.30.140.299

Received: 2021/02/04; Accepted: 2021/05/10; Published Online: 01 Apr 2022;

Use your device to scan and read the article online



Corresponding Information: Hossein Saremi,

Dept. of Orthopedics, Faculty of Medicine, Hamadan University of Medical Sciences, Hamadan, Iran E-Mail:

Hosseinsaremi.shoulder@gmail.com

ABSTRACT

This is a report of a 17-year-old wrestler who had suffered from a sport injury during an international competition that led to recurrent shoulder dislocation. Physical examination showed that he had a severe ligamentous laxity. In the magnetic resonance images there were combined humeral avulsion of the glenohumeral ligament (HAGL) and Bankart lesions. Combination of Bankart and HAGL lesions, severe ligamentous laxity, being adolescent and requiring a full recovery to resume wrestling professionally, made this case unique. Here we explain his imaging and arthroscopic findings, the technique used for arthroscopic repair, and his midterm follow-up results.

Keywords: HAGL lesion, Bankart lesion, Shoulder dislocation



Copyright © 2022, This is an original open-access article distributed under the terms of the Creative Commons Attribution-noncommercial 4.0 International License which permits copy and redistribution of the material just in noncommercial usages with proper citation.

Introduction

Humeral avulsion of the glenohumeral ligament (HAGL) lesion is avulsion of the inferior glenohumeral ligament from the anterioriferior humeral neck. It can complicate the anterior shoulder dislocation and it should be considered when evaluating a patient's magnetic resonance imaging (MRI) results and during arthroscopy. In this report, we present the case of an adolescent professional wrestler who suffered from recurrent anterior shoulder dislocation. He regained his previous sports ability after HAGL and Bankart lesions repair despite having severe ligamentous laxity.

Case Presentation

The patient was a 17-year-old wrestler who had suffered from a sport injury in an international competition six months before referring to our clinic. He was right hand- dominant and described the injury to his right shoulder as follows: "When I put my hand over the shoulder of my opponent who had bent over his waist, he raised and turned my arm (abduction and external rotation). I felt an acute and severe pain in my shoulder and could not continue the match". His shoulder was

dislocated and after reduction and four weeks of immobilization, he insisted on resuming his professional wrestling. However, he encountered another dislocation during a noncompetitive exercise.

Physical examination showed pain and apprehension at 90 degrees of abduction. Jerk and sulcus tests had no remarkable results. There was no impingement, muscle atrophy or weakness. The left shoulder examination was normal. Interestingly, the Beighton score for ligamentous laxity was 9, indicating severe ligamentous laxity. Conventional anteroposterior and lateral radiography showed no notable results. However, MRI results demonstrated J sign, indicating a HAGL lesion (Figure 1).

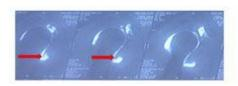

Figure 1. J sign, MRI finding of HAGL lesion

We did an arthroscopic repair for the patient. Under general anesthesia examination, the anterior instability was obvious. We entered the joint into the posterior portal, and examined all the 15 areas emphasized by Snyder for diagnostic arthroscopy (1). The anterior-inferior glenohumeral ligament was detached from the humerus in the antero-inferior part and the muscular part of the subscapularis was visualized clearly (Figure 2). The posterior-inferior glenohumeral ligament was intact. There was a small Bankart lesion as detachment of the anteroinferior labrum from the glenoid (Figure 3).

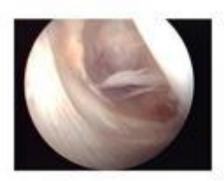

Figure 2. From posterior viewing portal, muscular part of SSC is visible clearly as anteroinferior capsule is detached from humerus

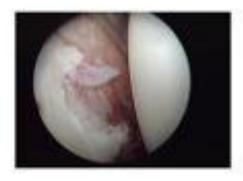

Figure 3. Bankart lesion of antero inferior of Glenoid

First, we made a 5 o'clock portal through the subscapularis tendon without inserting a cannula to prevent iatrogenic damage to the muscle and tendon. Then we made fresh the area of detachment of the ligamentocapsular complex on the humerus (Figure 4). We inserted the anchor suture. Then we repaired the avulsion using a lasso suture passer from the anterior portal.

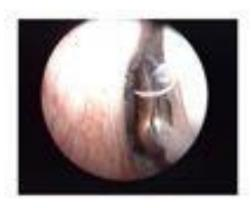

Figure 4. Using shaver to refresh the insertion site of ligament on the humerus before inserting the anchor suture

After knot tying, we probed the area to be certain about the integrity of the ligamentocapsular attachment (Figure 5). Afterwards, we repaired the Bankart lesion using another anchor suture and finished the surgery.

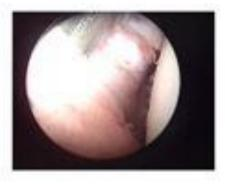

Figure 5. Integrity of ligamentocapsular attachment is probed after the rapair

The post-surgery shoulder immobilization continued for six weeks. Then passive and active shoulder exercises started seriously. In the 3 years follow-up, the patient had no range of motion restriction, had resumed doing sports and had reached his previous ability without any complaint of pain or instability.

Discussion

There are many studies on the pathology of traumatic anterior shoulder instability. The most common pathology seems to be the capsulolabral separation from the glenoid (Bankart lesion) that occurs in about 80% of the cases (2-11). Still, some of the common injuries include capsular laxity or actual humeral insertion avulsion (11-14).

Some of the uncommon shoulder injuries associated with shoulder instability are HAGL lesions. In the presence of a humeral avulsion of the capsule, Nicola seems to be the first to have reported four out of five acute cases of dislocation and six out of 25 recurrent dislocations. This was confirmed with a successive

cadaver study in which he dislocated 50 cadaver shoulders (15). Based on his findings the capsule tears off the humerus with hyper abduction (105") and external rotation; however, there will be a Bankart lesion when hyper abduction is associated with impaction.

In a study by Wolf, 64 shoulders with anterior instability were studied (13). Six shoulders had HAGL lesions, 47 had Bankart lesions, and 11 had capsular laxity. All patients with HAGL lesions had a single traumatic episode as the inciting event in the cause of their anterior instability.

Rhee et al., studied 316 cases undergoing surgery for anterior shoulder instability. They analyzed the cases with HAGL lesions (2%). The range of motion showed 1° loss in forward flexion and 15° loss in external rotation in the last follow-up. They recommended an in-depth examination for Bankart lesion and its associated lesions, including HAGL lesion, to lower the risk of re-dislocation. They stated that the surgeon ought to consider the possibility of a post-surgery loss of external rotation in repairing an HAGL lesion. Thus, s/he should follow an active rehabilitation protocol to have successful results (16).

In a study, Magee investigated a thousand consecutive conventional shoulders. The patients with shoulder pain took MRI to determine the presence of HAGL lesion and its associated lesions (17). A total of 743 patients underwent surgery. 23 HAGL lesions were reported. Among them, 16 HAGL lesions were observed on prospective MR reading and 17 HAGL lesions were observed on retrospective MR consensus reading. Still, he could not observe six HAGL lesions on retrospective consensus reading. There was a 1.6% prevalence amongst all MR examinations, and 2.1% among MR examinations for those who underwent surgery. Hill-Sachs lesion and subscapularis tendon tears were the common injuries associated with HAGL lesions. There were anterior labral tears in only six cases despite Hill-Sachs deformities in 16 patients. Thus, he recommended that we must carefully evaluate the presence of a HAGL lesion in patients with Hill-Sachs lesion without anterior labral tears. Since HAGL lesion was not diagnosed in six of 23 patients, he argued that when the patient is referred late, it is likely that scarring has occurred at the injury site making HAGL lesion diagnosis on MR examination very difficult.

HAGL lesion can complicate the anterior shoulder dislocation in about 2% of cases. MR is useful in HAGL lesions' diagnosis. MR demonstrates disruption of the inferior glenohumeral ligament at the humeral attachment site on a coronal oblique image. MR arthrogram is useful because it shows extravasation of contrast material. This is through the region of capsular avulsion from the humeral head. An MRI finding associated with HAGL lesions is the "J sign". It shows that rather than the normal U shape, the inferior glenohumeral ligament is displaced inferiorly with a J shape (18, 19). Other shoulder injuries associated with an HAGL injury have a high prevalence. Bui-Mansfield et al., reported 68% incidence for the other associated injuries (18). Magee reported 95% incidence for the other associated injuries (17). Hill-Sachs and subscapularis tendon lesions were the most frequent lesions. In the late referred cases, scaring and thickening of the inferior glenohumeral ligament may interfere with MRI diagnosis. So, an accurate and complete arthroscopic evaluation is necessary especially if Hill-Sachs lesion is not associated with an obvious Bankart lesion in the MRI evaluation of shoulder dislocation.

Concomitant presence of the three different pathologies of shoulder dislocation, including Bankart and HAGL lesions, and severe ligamentous laxity in an adolescent athlete, and full recovery and return to the same level of professional wrestling make this case unique regarding its pathology and arthroscopic treatment result of the anterior shoulder dislocation.

Conclusion

None.

Acknowledgments

None.

Conflict of Interest

None.

References

- 1. Snyder SJ, Karzel RP. Shoulder arthroscopy,3th edition. Wolters Kluwer.philadelphia,(2015),13-
- 2. 2, Yiannakopoulos CK, Mataragas Antonogiannakis E. A comparison of the spectrum of intra-articular lesions in acute and chronic anterior shoulder instability. Arthroscopy ;2007; 985-90.

[DOI:10.1016/j.arthro.2007.05.009] [PMID]

- Saremi H, Saneii A, Goodarzi B. Midterm clinical results of Bankart repair, Bankart remplissage, and Latarjet procedures for treating recurrent anterior shoulder dislocation. Adv Hum Biol 2021;11:S22-6. [DOI:10.4103/aihb.aihb 22 21]
- Bankart ASB. The pathology and treatment of recurrent dislocation of the shoulder joint. Br J 1938;26:23-29. [DOI:10.1002/bjs.18002610104]
- Neviaser TJ. The anterior labroligamentous periosteal sleeve avulsion lesion: a cause of anterior instability of the shoulder. Arthroscopy

- 1993: 9(1): 17-21. [DOI:10.1016/S0749-8063(05)80338-X]
- 6. Saremi H. Interstitial tear of the subscapularis tendon, arthroscopic findings and technique of repair. Arch Bone Joint Surgery. 2016; 4:177-80,
- 7. Levine WN, Flatow EL. The pathophysiology of shoulder instability. Am J Sports Med 2000; 28(6): [DOI:10.1177/03635465000280062501] 910-7 [PMID]
- 8. Milano G, Grasso A, Russo A, et al. Analysis of risk factors for glenoid bone defect in anterior shoulder instability. Am J Sports Med 2011; 39(9): 1870-6. [DOI:10.1177/0363546511411699] [PMID]
- 9. Postacchini F, Gumina S, Cinotti G. Anterior shoulder dislocation in adolescents. J Shoulder Elbow 2000: 9(6): 470-4. Surg [DOI:10.1067/mse.2000.108385] [PMID]
- 10. Altchek DW, Warren RF, Skyhar MJ, Ortiz G. Tplasty modification of the Bankart procedure for multidirectional instability of the anterior and inferior types. J Bone Joint Surg Am 1991; [DOI:10.2106/00004623-73:105-112. 19917301<u>0-00013</u>] [PMID]
- 11. Kim DS, Yoon YS, Yi CH. Prevalence comparison of accompanying lesions between primary and recurrent anterior dislocation in the shoulder. Am J Sports Med. 2010; 38(10): 2071-6 [DOI:10.1177/0363546510371607] [PMID]
- 12. Saremi H, Yavarikia A, Jafari N. Generalized ligamentous laxity: an important predisposing factor for shoulder injuries in athletes. Iran Red Med 2016;18(6):e38903. Crescent J. [DOI:10.5812/ircmj.38903]
- 13. Wolf EM, Cheng JC, Dickson K. Humeral avulsion of glenohumetal ligaments as a cause of anterior shoulder instability. Arthroscopy. 1995;

- 11:600-607. [DOI:10.1016/0749-8063(95)90139-
- 14. Warner JJP, Johnson D, Miller MD, Caborn DNM. Technique for selecting capsular tightness in repair of anterior-inferior shoulder instability. J 1995;4:352-364. Shoulder Elbow Surg. https://doi.org/10.1016/S1058-2746(95)80152-9 https://doi.org/10.1016/S1058-2746(95)80029-8 [DOI:10.1016/S1058-2746(95)80019-0]
- 15. Nicola T. Anterior dislocation of the shoulder: The role of the articular capsule. J Bone Joint Surg Am. 1942;25:614-16.
- 16. Yong Girl Rhee, Nam Su Cho. Anterior shoulder instability with humeral avulsion of the glenohumeral ligament lesion, J Shoulder Elbow 2007;16:188-92. [DOI:10.1016/j.jse.2006.06.017] [PMID]
- 17. Thomas M. Prevalence of HAGL lesions and associated abnormalities on shoulder MR examination. Skeletal Radiol. 2014; 43:307-13 [DOI:10.1007/s00256-013-1778-1] [PMID]
- 18. Bui-Mansfield L, Taylor D, Uhorchak J, et al. Humeral avulsions of the glenohumeral ligament: imaging features and a review of the literature. AJR Am J Roentgenol. 2002;179:649-55. [DOI:10.2214/ajr.179.3.1790649] [PMID]
- 19. Melvin J, MacKenzie J, Nacke E, et al. MRI of HAGL lesions: four arthroscopically confirmed cases of false-positive diagnosis. AJR Am J Roentgenol. 2008;191:730-4. [DOI:10.2214/AJR.07.3631] [PMID]

How to Cite This Article:

Saremi H. Combined HAGL and Bankart Lesions in an Adolescent Athlete with Ligamentous Laxity and Recurrent Shoulder Dislocation, J Adv Med Biomed Res. 2022; 30(140): 299-302.

Download citation:

BibTeX | RIS | EndNote | Medlars | ProCite | Reference Manager | RefWorks

Send citation to:





